

## **SKIN**mages

### **Evolving Pink Papule in a Young Female**

Rachel Tannenbaum, MD<sup>1</sup>, Bernice Yan, MD<sup>1</sup>, Hongbei Wang, MD<sup>1</sup>, Pooja R. Shah, MD<sup>1</sup>

<sup>1</sup> Northwell Health Department of Dermatology, New Hyde Park, New York

### ABSTRACT

Eccrine porocarcinoma (EPC) is a rare cutaneous adnexal tumor derived from sweat glands. Typically, EPC presents as a nonspecific erythematous papule or nodule most commonly on the head, neck, or lower extremities of females in the sixth or seventh decade of life. This tumor may arise from an existing benign eccrine poroma or occur de novo. Herein, we report a case of a growing erythematous nodule with overlying telangiectasia on the lower extremity of a woman in her twenties. Biopsy revealed a cyst-like lesion beneath the epidermis comprised of clear fluid material. Both solid and cystic components were present alongside pleomorphic tumor cell aggregates characterized by mitotic figures, hyperchromasia, and necrosis. The combination of clinical presentation and the presence of ductal structures on histopathologic analysis led to a diagnosis of EPC. This case reinforces the critical importance of histopathologic analysis of a nonspecific lesion that has evolved over time and may resemble other forms of cutaneous malignancy.

A woman in her 20's presented with a right knee papule that had been present since childhood but grew larger and firmer over the past two years. (Figure 1). She denied any symptoms. Examination showed a pink, translucent, firm papule with telangiectasias on the right knee without palpable regional lymphadenopathy. A 5-mm punch biopsy was performed. (Figure 2). Histopathology revealed a cyst-like lesion below the epidermis with clear fluid-like material. Solid and cystic components with aggregates of pleomorphic tumor cells containing mitotic figures, hyperchromasia, and necrosis were present, with ductal structures within tumor cell aggregates, consistent with an eccrine (EPC). porocarcinoma The patient underwent wide local excision (WLE) with negative histopathology. margins on Ultrasound did not reveal abnormal lymph

nodes. Three months later, local clinical lymphadenopathy was appreciated. Ultrasound-guided fine needle aspiration was performed, which was negative for carcinoma and favored a reactive process. The patient will continue serial monitoring long-term.

EPC is a rare cutaneous adnexal tumor derived from eccrine sweat glands. Some studies report that it arises from an existing eccrine poroma, while others suggest that it occurs de novo.<sup>1</sup> EPCs most commonly occur in the sixth or seventh decade, though cases range from 6 months to 97 years.<sup>1</sup> Lesions are nonspecific but can present as an erythematous papule with ulceration or crusting. On dermoscopy, EPCs contain linear irregular vessels surrounded by structureless white-pink halos

# SKIN

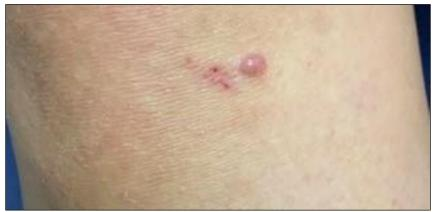

Figure 1. Pink, translucent, firm papule on patient's right inferior knee.

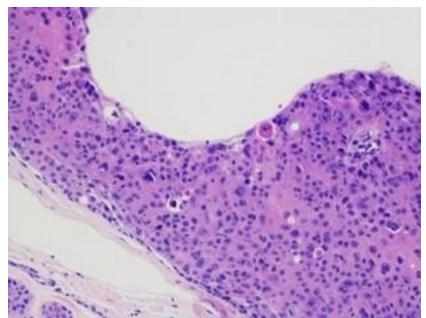

**Figure 2.** Original magnification x 200, hematoxylin and eosin staining. Histopathologic findings include a cyst-like lesion with solid components containing aggregates of pleomorphic tumor cells with ductal structures, mitotic figures, hyperchromatic nuclei, and cellular necrosis.

representing the mesh-like proliferation of involved tumor cells.<sup>1</sup> Histopathology shows clonal proliferation of atypical cells with interspersed ductal differentiation. Lymph node metastases at diagnosis occur in approximately 30% of cases, discovered by clinical examination or by sentinel node biopsy.<sup>2</sup> Currently, no guidelines exist regarding routine lymph node evaluation for EPC due to its rare nature.

The presence of a solitary firm, growing pink papule led to consideration of a broad differential diagnosis, including dermatofibroma, amelanotic melanoma, and nodular basal cell carcinoma (BCC). Dermatofibromas dermal are benign proliferations of fibroblasts commonly on the lower extremities. The most common variant. common fibrous histiocytoma, appears microscopically as an ill-defined dermal lesion of fibroblasts, macrophages, and blood vessels. with possible extension to

September 2023 Volume 7 Issue 5

subcutaneous fat, often with interlacing fascicles of spindle cells within a loose collagenous stroma.<sup>3</sup> Amelanotic melanoma, a rare melanoma subtype, most commonly affects the limbs of females over 50 years, and appears as an erythematous macule, skin-colored dermal plaque, or exophytic nodule lacking pigmentation.<sup>4</sup> BCC, the most common skin cancer, often affects sunexposed areas in individuals after the fifth decade of life.<sup>5</sup> Nodular BCCs are shiny, smooth, pearly papules or nodules, with rolled borders and arborizing telangiectasias. Histopathology reveals discrete nests of malignant basaloid cells in the dermis, peripheral palisading, and mucoid stroma with plump spindle cells.

Management of EPC has historically included a combination of chemotherapy, radiation, and surgery. More recently, surgery has been the primary treatment, with adjuvant chemotherapy for metastases or recurrence. According to results from the National Cancer Database, WLE is the most common treatment approach, though other studies have suggested Mohs surgery as an efficacious and safe approach.<sup>2</sup>

Conflict of Interest Disclosures: None

Funding: None

Corresponding Author: Pooja R. Shah, MD 1991 Marcus Avenue, Suite 300, New Hyde Park, NY Email: <u>pshah12@northwell.edu.</u>

#### **References:**

- 1. Uchiyama J, Jardim MML, Valente NYS, Camargo MFVC. The transition between a poroma and a porocarcinoma evidenced by the dermoscopy. An Bras Dermatol. 2019 Mar-Apr;94(2):230-232. doi: 10.1590/abd1806-4841.20197280. Epub 2019 May 9.
- 2. Salih AM, Kakamad FH, Baba HO, et al. Porocarcinoma; presentation and management, a meta-analysis of 453 cases. *Ann*

*Med Surg (Lond).* 2017 Jun 20;20:74-79. Doi: 10.1016/j.amsu.2017.06.027. eCollection 2017 Aug.

- Alves JVP, Matos DM, Barreiros HF, Bartolo EAFLF. Variants of dermatofibroma – a histopathological study. *An Bras Dermatol.* May-Jun 2014;89(3):472-477. Doi: 10.1590/abd1806-4841.20142629.
- Gong HZ, Zheng HY, Li J. Amelanotic melanoma. *Melanoma Res.* 2019 Jun;29(3):221-230. Doi: 10.1097/CMR.0000000000000571.
- Cameron MC, Lee E, Hibler BP, et al. Basal cell carcinoma: Epidemiology; pathophysiology; clinical and histological subtypes; and disease associations [published correction appears in J Am Acad Dermatol. 2021 Aug;85(2):535]. J Am Acad Dermatol. 2019;80(2):303-317. doi:10.1016/j.jaad.2018.03.060

September 2023 Volume 7 Issue 5